





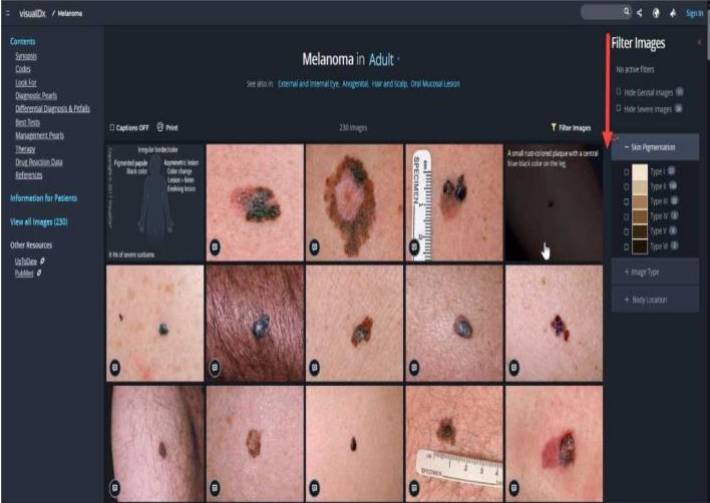



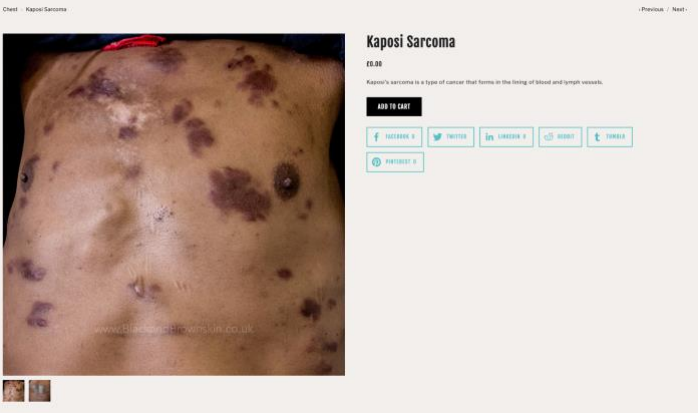


## SKIN OF COLOUR Skin Cancer Image Sources

Resource Title	Description and LINK to access	Example
<b>Journal of American Academy of Dermatology Skin of Color Image Atlas</b>	<p><a href="https://www.jaad.org/collection-skin-of-color-images">https://www.jaad.org/collection-skin-of-color-images</a></p> <ul style="list-style-type: none"> <li>• Can browse by disease</li> <li>• Linked to articles</li> <li>• Multiple examples of each disease available</li> </ul>	<p>Neoplasms- Malignant</p> <div style="display: flex; justify-content: space-around;"> <div style="text-align: center;">  <p><b>Muir-Torre Syndrome</b> A 4-mm hypopigmented papule (circled) <a href="#">View Article</a> <a href="#">View Full-Size Image</a></p> </div> <div style="text-align: center;">  <p><b>Penile Basal Cell Carcinoma</b> <a href="#">View Article</a> <a href="#">View Full-Size Image</a></p> </div> <div style="text-align: center;">  <p><b>Periungual squamous cell carcinoma.</b> Initial presentation as a scaly hyperpigmented papule at the base of the nail plate with longitudinal melanonychia and nail dystrophy <a href="#">View Article</a> <a href="#">View Full-Size Image</a></p> </div> </div>
<b>American Academy of Dermatology Section: Skin Cancer in People of Color</b>	<p><a href="https://www.aad.org/public/diseases/skin-cancer/types/common/melanoma/skin-color">https://www.aad.org/public/diseases/skin-cancer/types/common/melanoma/skin-color</a></p> <ul style="list-style-type: none"> <li>• Specific to skin cancer diagnosis and recognition</li> </ul>	<div style="display: flex; justify-content: space-around;">    </div> <p>Skin cancer in African Americans: Skin cancer often develops on parts of the body that get less sun like the bottom of the foot, lower leg, and palms. This cancer may also begin under a nail, around the anus, or on the genitals.</p>
<b>Skin of Color Society</b>	<p><a href="https://skinofcolorsociety.org/skin-of-color-">https://skinofcolorsociety.org/skin-of-color-</a></p>	<p>Offers a list of 34 textbooks that focus on skin of colour</p>

<p><b>Section: Skin of Color Dermatology Textbooks</b></p>	<p><a href="https://dermatology-textbooks/">dermatology-textbooks/</a></p> <ul style="list-style-type: none"> <li>• Offers more detailed information on SoC (skin of colour) disease presentations</li> <li>• Geared towards audience of medical learners or healthcare professionals</li> <li>• General public may find it difficult to access or understand this content</li> </ul>	<p>dermatologic disease presentations</p>
<p><b>Visual DX *</b></p>	<p>Image Database: <a href="https://www.visualdx.com/visualdx/diagnosis/melanoma?diagnosisId=51936&amp;moduleId=101#view=images">https://www.visualdx.com/visualdx/diagnosis/melanoma?diagnosisId=51936&amp;moduleId=101#view=images</a></p> <p>Blog post: <a href="https://www.visualdx.com/blog/detecting-skin-cancer-in-skin-of-color/">https://www.visualdx.com/blog/detecting-skin-cancer-in-skin-of-color/</a></p> <ul style="list-style-type: none"> <li>• Clinical decision support tool with 45,000 images of medical conditions and a differential diagnosis builder with 3,500 diagnoses. VisualDx is a leading skin of colour atlas, and around a third of the images are skin type IV, V, or VI on the Fitzpatrick scale</li> <li>• Requires subscription</li> </ul>	

<p><b>Skin Deep</b></p>	<p>Database of images with SoC dermatologic skin presentations: <a href="https://dftbskindeep.com/diagnoses-gallery/">https://dftbskindeep.com/diagnoses-gallery/</a></p> <ul style="list-style-type: none"> <li>Newly developed resource; skin cancer images to be added soon</li> </ul>	
<p><b>Derm Net New Zealand Skin of Color Database</b></p>	<p><a href="https://dermnetnz.org/topics/cutaneous-squamous-cell-carcinoma-in-skin-of-colour">https://dermnetnz.org/topics/cutaneous-squamous-cell-carcinoma-in-skin-of-colour</a></p> <ul style="list-style-type: none"> <li>Several examples of basal cell carcinoma, squamous cell carcinoma and melanoma available</li> </ul>	

<p><b>See My Skin</b></p>	<p><a href="https://www.seemyskin.com/">https://www.seemyskin.com/</a></p> <ul style="list-style-type: none"> <li>• Database designed to search for conditions on skin of colour and connect patients with dermatologists (focused on improving quality of care for Black, Latin and Indigenous populations through educational articles, access and data, and sourcing images in partnership with VisualDx)</li> <li>• Several examples of basal cell carcinoma, squamous cell carcinoma and melanoma available</li> </ul>	
<p><b>Mind the Gap</b></p>	<p><a href="https://www.blackandbrownskin.co.uk/chest">https://www.blackandbrownskin.co.uk/chest</a></p> <ul style="list-style-type: none"> <li>• Traditionally used as a handbook of clinical signs and symptoms in black and brown skin, but is now available to be downloaded online</li> <li>• Limited examples of skin cancer varieties</li> </ul>	

## Brown Skin Matters

<https://brownskinmatters.com/>

- Community sourced database of dermatological conditions on non-white skin
- Currently does not contain any skin cancer images
- Could help patients see examples of items on the skin cancer differential diagnosis

## Browse skin conditions.

ACNE KELOIDALIS MICHAE  
ANNULAR WART  
ANT BITES  
BROWN RECLUSE BITE  
CANDIDA DERMATITIS  
CHICKENPOX  
CHILBLAINS  
COMEDONES  
CONGENITAL DERMAL  
MELANOCYTOSIS  
DERMATOGRAPHIA  
DYSIDROTIC ECZEMA  
ECZEMA  
ERYTHEMA AB IGNE  
ERYTHEMA MULTIFORME  
FLEA BITES  
GIANTOTTI-CROSTI  
GIANT MELANOCYTIC NEVUS  
HAND FOOT AND MOUTH  
HEAT RASH  
HIVES  
HYPERPIGMENTATION



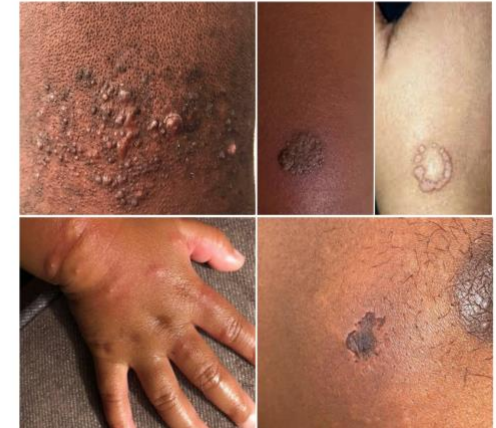

Prepared By: Rebecca Lena MD (C)  
University of Toronto Faculty of Medicine  
Version: 08/15/22